Revista Española de Cardiología Document downloaded from http://www.elsevier.es, day 03/07/2025. This copy is for personal use. Any transmission of this document by any media or format is strictly prohibited. García-Blas S, et al. Long-term outcome of non-obstructive coronary arteries and angiographic subtypes in non-ST elevation myocardial infarction.

SUPPLEMENTARY DATA

Figure 1 of the supplementary data.

Patient flowchart

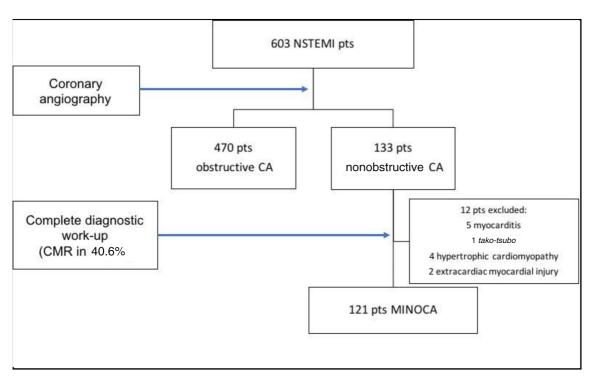

NSTEMI, non–ST-segment elevation myocardial infarction; pts, patients; CA, coronary arteries; CMR, cardiac magnetic resonance; MINOCA, myocardial infarction with nonobstructive coronary arteries.